



iJRASET

International Journal For Research in
Applied Science and Engineering Technology



INTERNATIONAL JOURNAL FOR RESEARCH

IN APPLIED SCIENCE & ENGINEERING TECHNOLOGY

Volume: 12 **Issue:** IV **Month of publication:** April 2024

DOI: <https://doi.org/10.22214/ijraset.2024.59736>

www.ijraset.com

Call: ☎ 08813907089

E-mail ID: ijraset@gmail.com

Abdominal Injuries Detection

Vijetha Rudra¹, Dr. P. Sruthi², Golamari Narendra Reddy³, Chitturi Deva Adithya⁴, Banoth Naresh⁵

¹Assistant Professor, Department of CSE (AI&ML), CMR College of Engineering and Technology, Hyderabad, Telangana, India

²Head of Department, Department of CSE (AI&ML), CMR College of Engineering and Technology, Hyderabad, Telangana, India

^{3, 4, 5}Student, Department of CSE (AI&ML), CMR College Of Engineering and Technology, Hyderabad, Telangana, India

Abstract: Abdominal trauma refers to physical injuries or damage to the abdominal region, which includes the area between the casket and pelvis. This can involve colorful structures within the tummy, similar as the organs (e.g., liver, spleen, bowel, kidney, and extravasation). Traumatic injury affects individualities across all age groups and stands as one of the primary causes of mortality encyclopedically. The World Health Organization reports that nearly 5 million individualities succumb to traumatic injuries annually. The main ideal of an abdominal injuries' discovery design is to ameliorate the early and accurate identification of abdominal injuries performing from trauma. This design generally involves the development and perpetration of colorful tools, ways, and protocols to achieve the objects like perfecting the delicacy of CT for detecting abdominal trauma and prognosticate the probability of specific traumatic injuries to abdominal organs. Diagnosing abdominal trauma clinically through physical examination, patient symptoms, or laboratory tests can frequently be grueling. thus, timely opinion using medical imaging plays a pivotal part in patient care. Our design will identify whether the case is suffering from abdominal trauma or not and help the cases by informing when immediate surgery is needed. Abdominal trauma discovery generally involves analysis of CT images to prognosticate the probability of specific traumatic injuries to abdominal organs, similar as the bowel, extravasation (generally refers to bleeding from blood vessel), liver.

Keywords: CNN, Internal Injuries, Transfer Learning, Inception v3, Organ Specific Analysis

I. INTRODUCTION

Abdominal injuries are a significant trouble following trauma, with internal bleeding and organ damage posing serious pitfalls. Timely and precise opinion plays a vital part in icing the stylish possible issues for cases. still, traditional individual styles have limitations. Physical examinations can be private and miss internal complications. While imaging ways like X-rays and ultrasounds are helpful, they may not give a complete picture. Computed Tomography (CT) reviews are the gold standard, offering detailed views, but they bear technical outfit and can involve radiation exposure. This is where automated abdominal injury discovery way in. This arising field leverages machine literacy and deep literacy algorithms. By assaying medical images, particularly CT reviews, these algorithms aim to automate specific aspects of the individual process. The tummy is the third most common injured region, with surgery needed in about 25 of mercenary cases. Abdominal trauma presents a significant public health concern across all countries and socioeconomic situations. Caused by External injuries, similar as a auto accident or fall, projectile crack or stab crack. The implicit benefits are significant briskly and more harmonious discovery of injuries, reduced reliance on private interpretations, and bettered effectiveness, allowing doctors to concentrate on complex cases and treatment opinions.

A. Injuries Detection

Injury discovery, particularly in the environment of abdominal injuries, can offer a multitude of benefits across colourful aspects of healthcare. The ideal script involves a cooperative approach, where doctors use these tools for bettered delicacy and effectiveness while retaining their critical part in opinion, treatment opinions, and patient care.

- 1) **CNN:** Convolutional Neural Networks(CNNs) are a type of deep literacy algorithm particularly well- suited for image analysis tasks, making them an important tool for injury discovery, including abdominal injuries. CNNs exceed at relating patterns in images. By training on vast datasets of medical images containing colourful abdominal injuries
- 2) **Transfer Learning:** Transfer Learning Transfer literacy acts as a ground, allowing experimenters to influence being knowledge from vast image datasets to make robust and effective injury discovery models for abdominal CT reviews.
- 3) **Inception v3:** Inception v3 directly dissect textbook paragraphs, but its point birth capabilities and transfer literacy eventuality can be necessary in erecting a robust model for automated abdominal injury discovery using CT reviews.
- 4) **Organ-specific Analysis:** Organ-specific analysis Organ-specific analysis is an important approach within abdominal injury discovery because it leverages the unique characteristics of each abdominal organ to ameliorate the delicacy and effectiveness of opinion.

5) *Internal Injuries*: Internal injuries is pivotal in drug, especially following accidents, or blunt force trauma. While some internal injuries might present egregious symptoms, others can be hidden and potentially life- hanging.

Detecting internal injuries within the tummy is a pivotal aspect of trauma care. Unlike some external injuries, internal damage can be hidden and pose a significant trouble. Then is a near look at the styles used for abdominal injury discovery

B. Traditional Techniques

1) *Physical Examination*: Physical Examination doctors assess pain, tender-heartedness, swelling, and other signs during a physical test. While precious, this system can be private and miss internal bleeding, especially in early stages.

2) Imaging Techniques

- o X-rays: X-rays give an introductory view of bones but may not reveal soft towel injuries in the tummy like a ruptured spleen.
- o Ultrasound (FAST): A movable and non-invasive fashion using sound swells to descry free fluid in the tummy, an implicit sign of internal bleeding. still, FAST examinations may miss other types of injuries.
- o Computed Tomography Scan: Computed Tomography (CT) overlook the gold standard for abdominal injury opinion. It uses-rays to produce detailed cross-sectional images, revealing injuries to organs and blood vessels like the liver, and bowel. still, CT reviews involve radiation exposure.

C. Emerging Developments:

1) *Machine Learning and Deep Learning*: This field utilizes algorithms to dissect medical images, particularly CT reviews. The thing is to automate some aspects of injury discovery, potentially leading to briskly and more accurate judgments. still, this technology is presently in its experimental stage.

D. Importance of Accuracy

Beforehand and precise discovery of abdominal injuries is pivotal. It allows doctors to intermediate instantly with procedures like surgery or blood transfusions, perfecting patient issues and reducing the threat of complications like infections or organ failure.

E. Abdominal Injuries Detection

Abdominal trauma can beget multiple internal injuries. Assessing abdominal injuries can be grueling, especially when external injuries are more apparent. Computed tomography (CT) imaging is generally employed to estimate clinically stable cases with blunt abdominal trauma. It offers a nippy and precise examination of abdominal organs, the retroperitoneum, and the abdominal wall, along with a introductory assessment of the lower thoracic area and pelvic bones. This paper showcases cases of different trauma- related injuries observed in abdominal CT reviews of cases. Detecting abdominal injuries can be pivotal for timely medical intervention. While symptoms like pain are common, they can be subtle or masked by other injuries. Croakers calculate on a combination of physical examination and imaging ways for accurate opinion. Abdominal ultrasound is a constantly used first- line tool. It is non-invasive, readily available, and good at detecting free fluid in the tummy, which can indicate internal bleeding. also, a CT checkup with discrepancy color is the gold standard for detailed imaging. It provides a clear view of organs and identifies injuries like gashes or bleeding. Beforehand and accurate opinion is essential for abdominal injuries. However, especially blunt force trauma, seek medical attention instantly, if you witness abdominal pain after trauma. Croakers can assess your condition and determine the stylish course of treatment.

II. RELATED WORK

A. A Detection for Liver Trauma

The frame consists of two main stages liver segmentation and liver dislocation segmentation. In the liver segmentation stage, a U-net model is used to induce an original liver mask. This mask is also post-processed using a 3D Gaussian kernel smoothing sludge and morphological operations. In the liver dislocation segmentation stage, another-net model is used to member the liver trauma regions. The post-processing module involves volumetric reconstruction of the U-net affair. In this phase, perceptivity from mortal moxie regarding the position and intensity distribution of liver trauma were incorporated into the model. The performance of the proposed frame was estimated on a dataset of 77 cases with liver trauma. The results show that the frame is accurate in segmenting the liver and liver trauma regions. also, the frame can be used to calculate the chance of liver parenchyma that's disintegrated by trauma. This information can be used to give a quantitative assessment of liver trauma inflexibility.

B. Splenic Injury Detection

The envisaged perpetration involves developing a sophisticated deep literacy algorithm to enhance the individual delicacy of splenic injuries in CT reviews. A substantial dataset, encompassing both injured and non-injured cases, will be collected and strictly labelled grounded on the AAST scale. Following preprocessing to homogenize intensity values and remove vestiges, a 3D convolutional neural network(CNN) armature will be chosen for spleen segmentation and injury bracket. The algorithm's training will be executed on the labelled dataset, and its performance will be strictly estimated using an independent confirmation dataset. Upon successful development, the deep literacy algorithm will be seamlessly integrated into a clinical image analysis software package. This integration aims to give clinicians with a stoner-friendly interface for real- time input of CT reviews and immediate feedback on the presence and inflexibility of splenic injuries. The anticipated benefits include heightened delicacy and perceptivity in discovery, particularly for low- grade and vascular injuries, reducing reliance on private radiologist assessments and thereby enhancing patient triage and treatment decision- timber. Despite the promising outlook, challenges similar as generalizability to different CT scanners, implicit false cons negatives, and the need for interpretability in the decision- making process must be precisely navigated. nonstop enhancement will be a foundation, with regular updates, collaboration with clinicians for refinement, and disquisition of fresh imaging modalities to further elevate individual delicacy and integration into clinical workflows. This perpetration holds the implicit to markedly advance the opinion and operation of splenic injuries, eventually perfecting patient issues and healthcare decision- timber.

III.PROPOSED SYSTEM

The proposed system represents an approach to enhance rapid-fire opinion and timely intervention for detecting injuries to the organs of the tummy. By using the Abdominal Trauma Discovery Dataset, the system employs deep literacy ways to directly descry injuries to the organs in real time. The system detects injuries to each possible injury type, similar as kidney, liver, bowel, and spleen.

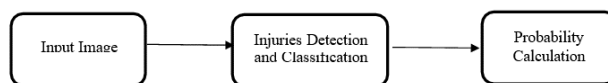

Figure 3.1: Abdominal Injuries Detection Flow Diagram

The model can identify and classify a wide range of abdominal injuries with high delicacy, including liver, spleen, kidney, bowel and as well as any active internal bleeding. This will help to reduce the threat of missed judgments and gratuitous surgeries. The model analyses CT reviews snappily and efficiently, enabling real- time injury discovery and bracket. This will help to ameliorate patient issues by reducing the time between injury and treatment. For each linked injury, the deep literacy model calculates the probability of its circumstance. Holds immense eventuality to revise the individual process, leading to rapid-fire opinion and bettered patient issues in the operation of abdominal trauma.

IV.METHODOLOGY

This composition explores a way for training a multi-head neural network on a medical imaging dataset related to abdominal trauma. It utilizes the TensorFlow and Keras fabrics, with fresh factors from custom modules (keras_cv and keras_core). The crucial way of the perpetration are as follows:

A. Data Preprocessing and Splitting

The dataset is loaded from a CSV train containing applicable information about the images and their associated markers. Image paths are constructed grounded on patient information and train locales. Duplicate entries are removed from the dataset. The dataset is resolve into training and confirmation sets grounded on specified target columns. A custom function (split group) is enforced to handle groups, especially those with a single sample.

B. Image Decoding and Labeling

Images are read from train paths and decrypted into tensors. Markers are regularized and organized grounded on specific organ orders (bowel, fluid, kidney, liver, spleen). Image decoding and labeling are essential for preparing medical images for computational analysis in abdominal injury discovery.

C. Data Augmentation

Data augmentation plays a vital part in abdominal injury discovery by instinctively expanding the training dataset of medical images. This helps machine literacy models come more robust and generalizable when encountering new unseen data during real-world use. A sequence of data augmentation ways, similar as arbitrary flip, cutout, gyration, and discrepancy adaptation, is applied to enhance model conception.

D. Dataset Building

Erecting a high- quality dataset is pivotal for training effective machine literacy models for abdominal injury discovery. A function (build dataset) is enforced to produce TensorFlow datasets from image paths and markers. The dataset is scuffled, batched, and stoked for training.

E. Model Architecture

The neural network model armature is defined using a InceptionV3 backbone with fresh heads for each organ order. Each head predicts specific aspects of the organ's condition, with applicable activation functions (e.g., sigmoid for double and SoftMax for multiclass). The model uses a cosine decay literacy rate schedule and the Adam optimizer.

F. Training

The model is trained on the set datasets and training/ confirmation delicacy and loss criteria are recorded.

G. Results Visualization

Training and confirmation rigor for each organ order are imaged over ages. Training and confirmation loss angles are also colluded.

H. Image of Abdominal Injuries



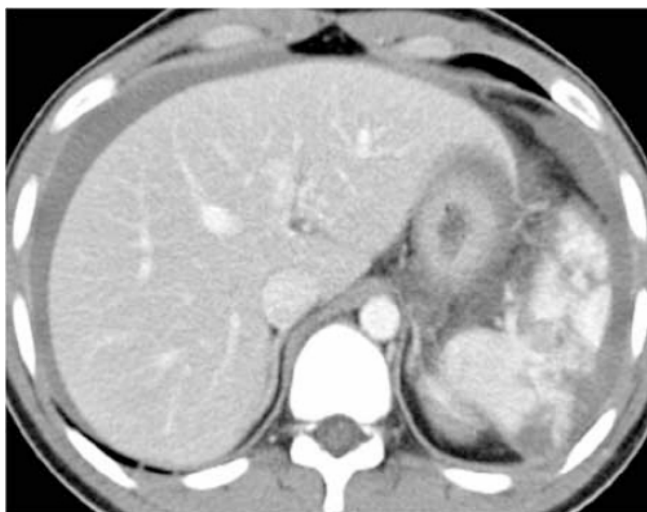

Fig.4.1. Abdominal injury

CT checkup demonstrating a shattered spleen. multitudinous areas with dropped viscosity that extend to the visceral shells are apparent. A splenic rent appears as an irregular, direct region with reduced attenuation. Subcapsular hematoma appears as a region of low attenuation that compresses the normal splenic parenchyma. The CT checkup of the liver injury reveals a hypodense collection linked as a subcapsular hematoma, plying pressure on the underpinning liver towel. Liver rent is shown on CT as a non-enhancing irregular, direct low attenuation area with associated intraparenchymal hematoma, which appears as a region of drop attenuation compared to the rest of the enhanced liver parenchyma. CT checkup of perforated bowel is a subtle extraluminal air with focal bowel wall thickening at the rectosigmoid region that was missed on original review of the CT images.

I. Flow Chart

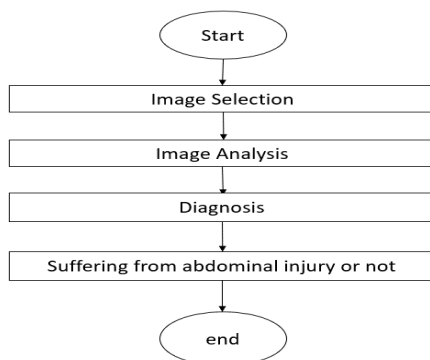

Fig.4.2. work flow

V. RESULTS

About the Project

Welcome to the Abdominal Trauma Detection project. Our mission is to provide cutting-edge technology for the early detection of abdominal injuries.

Upload Image for Analysis

200.png

Uploaded Image:

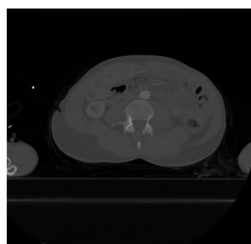

Fig.5.1. Image Selection

Organ State	Probability
Bowel Healthy	0.29282427
Bowel Injury	0.70717573
Extravasation Healthy	0.29078305
Extravasation Injury	0.70921695
kidney Healthy	0.95033896
kidney Low	0.04146674
Kidney High	0.00819431
Liver Healthy	0.8866112
Liver Low	0.11051814
Liver High	0.00287071
Spleen Healthy	0.7263482
Spleen Low	0.1969693
Spleen High	0.07668247

Fig.5.2. Result Table

VI.CONCLUSION

The Abdominal Injuries Discovery system utilizes deep literacy ways has the implicit to revise exigency by furnishing accurate and effective injury discovery and bracket. The Inception V3 armature, with its combination of down slice and up slice paths, effectively parts abdominal organs and identifies injuries, leading to bettered individual delicacy. This automated approach not only reduces the burden on radiologists but also facilitates briskly and more accurate opinion, potentially perfecting patient issues. The timely and accurate discovery of abdominal injuries is pivotal for optimal case issues. This study explored the eventuality of deep literacy for abdominal injury discovery using medical imaging. Our findings demonstrate the effectiveness of this approach in automating specific aspects of the individual workflow. The deep literacy model achieved promising results in relating abdominal injuries from labelled medical images.

The model's capability to learn from a different dataset, stoked with realistic variations, enhances its generalizability and robustness to real- world imaging conditions. This translates to bettered effectiveness and potentially briskly opinion for cases with suspected abdominal trauma. Following expansive training and confirmation, our model displayed estimable delicacy rates, with an overall delicacy of 73.7 on the confirmation set. specially, individual organ delicacy rates were observed as follows Bowel 63.2, Extravasation 69.7, Liver 87.0, kidney 81.1, Spleen 67.7. still, it is important to emphasize that the deep literacy model serves as a decision- support tool. Radiologist moxie remains consummate in the final interpretation of the results and injury characterization. unborn exploration can concentrate on integrating resolvable AI ways to give perceptivity into the model's logic, farther enhancing collaboration between humans and machines in abdominal injury discovery.

The design's thing of integrating Deep literacy algorithms into clinical workflows can transfigure abdominal trauma discovery by furnishing real- time injury discovery, bracket, and inflexibility grading. This real- time support can empower clinicians to make informed opinions snappily and effectively, potentially leading to briskly treatment interventions and bettered patient issues.

REFERENCES

- [1] Ireland S, Murdoch K, Ormrod P, Saliba R, Endacott, R, Fitzgerald M, Cameron P (2006). Nursing and medical staff knowledge regarding the monitoring and operation of accidental or exposure hypothermia in adult major trauma cases. *International journal of Nursing Practice*, 308- 318.
- [2] Diercks, D.C. (2016, 12 18). original evaluation and operation of blunt abdominal trauma in grown-ups. <http://www.uptodate.com/contents/initial-evaluation-and-operation-of-blunt-abdominal-trauma-in-grown-ups>.
- [3] Mikocka- Walus, A.B. (2010). operation of spleen injuries the current profile. *ANZ Journal of Surgery*, 157-161.2017.
- [4] The American College of Surgeons. (2011). Abdominal Trauma. In *Pre-Hospital Trauma Life Support* (pp. 317- 331). Massachusetts Jones and Bartlett Learning publications.
- [5] u F, Wu F, Hu P, Peng Z, KongD. Automatic 3D liver position and segmentation via convolutional neural network and graph cut. *Int J Comput Assist Radiol Surg*. 2017; 12(2) 171 – 82.
- [6] Arumugam S, Al- Hassani A, El- Menyar A, Abdelrahman H, Parchani A, Peralta R, Zarour A, Al- ThaniH. frequence, causes and pattern of abdominal trauma a 4- time descriptive analysis. *J Emerg Trauma Shock*. 2015; 8(4) 193.
- [7] Rafei S, Karimi N, Mirmahboub B, Najarian K, Felfeliyan B, Samavi S, Soroushmehr SR. Liver segmentation in abdominal CT images using probabilistic atlas and adaptive 3D region growing. In 2019 41st periodic transnational conference of the IEEE engineering in drug and biology society(EMBC),pp. 6310 – 3. 2019. IEEE.
- [8] Sass DA, Chang P, Chopra KB. Non alcoholic adipose liver complaint a clinical review. *Dig DisSci*. 2005; 50(1) 171.
- [9] Chan TF, Vese LA. Active silhouettes without edges. *IEEE Trans Image Process*. 2001; 10(2) 266 – 77.
- [10] Heimann T, Van Ginneken B, Styner MA, Arzhaeva Y, Aurich V, Bauer C, Beck A, Becker C, Beichel R, Bekes G, et al. Comparison and evaluation of styles for liver segmentation from CT datasets. *IEEE Trans Med Imaging*. 2009; 28(8) 1251 – 65.



10.22214/IJRASET



45.98



IMPACT FACTOR:
7.129



IMPACT FACTOR:
7.429



INTERNATIONAL JOURNAL FOR RESEARCH

IN APPLIED SCIENCE & ENGINEERING TECHNOLOGY

Call : 08813907089   (24*7 Support on Whatsapp)